

Figure 1

New . Rave Bave Brint Stog Dur			
	og Dur. 🗙 Close 👣 Persognel.	Exams Editexams	
Select the personnel type. Type la pelow.	Type last name Patient	IRIO	
apoin 1			
	and the second		
💒 raments 🛬Labbie, Jeannine	First Name	Mark	
Lackos, Donna	LestName		
	Middle Name	Anne de la company de la compa	
Ladson, David Ladson, Jennifer			
		55N (-123-45-6789	
Laigle, Margaret		2008 05/06/1972	
Lambert Frances		**************************************	Female
Section Setty Series Series		では、「ないでは、「ないでは、「ないでは、これでは、これでは、これでは、これでは、「ないでは、これでは、これでは、これでは、これでは、これでは、これでは、これでは、これ	
Standars, Paul			
हुई Landin, Julie			
Lane, Gwendolyn			
Lanford, John			
Langley, Emma			
Larry, Pearson			
🔆 Lasitter, Sarah			
			Le remain Version 24 m/2

Figure 2

** RAMS - [Lapointe, Mark W - 5551212, 10/06/ ** Elle Edit Exam Personnel Lools Window Help	5551212, 10/06/2000 00:00] ools: <u>W</u> indow <u>Help</u>	
New - 🖪 Save : 🗲 Pint 🔀 Log Out	ut 🗙 Close 🔲 Ekams 📋 EditEkams	
	Selection examificanthe list or the left assign	Exam Detail
Alford, Danell	CT Scan Mammogram /39	Requestiva 5551212
Blackwell, Ella Carroll, Fay		Reg. By ml
Deal, Donna Edwards, Shareon	Vitrasound X-Ray	Req Location Outpatient
Gingrass, Richard Kelly, Maida 34	AND UPRIGHT	Referred By Pressly, Jo
Lapointe, Mark W / 5551212, 1006/2000 00:00	abdorninal series Acromioclavicular Joint	56 / Section 1995 Section 1995
Pealson, Larry	····· Additional views, mammogram ···· Ap Chest	$32 o 120000 ext{AM}$
	BE W AIR CONTRAST	Republished Township
	Bilateral Femurs	
announce of the second	Bilateral Heels	· i
abdominal series Pending	9/26/00 1 0:41:1 3 AM 9/26/00 1 0:59:49 AM	
0)+		

Magure. 3

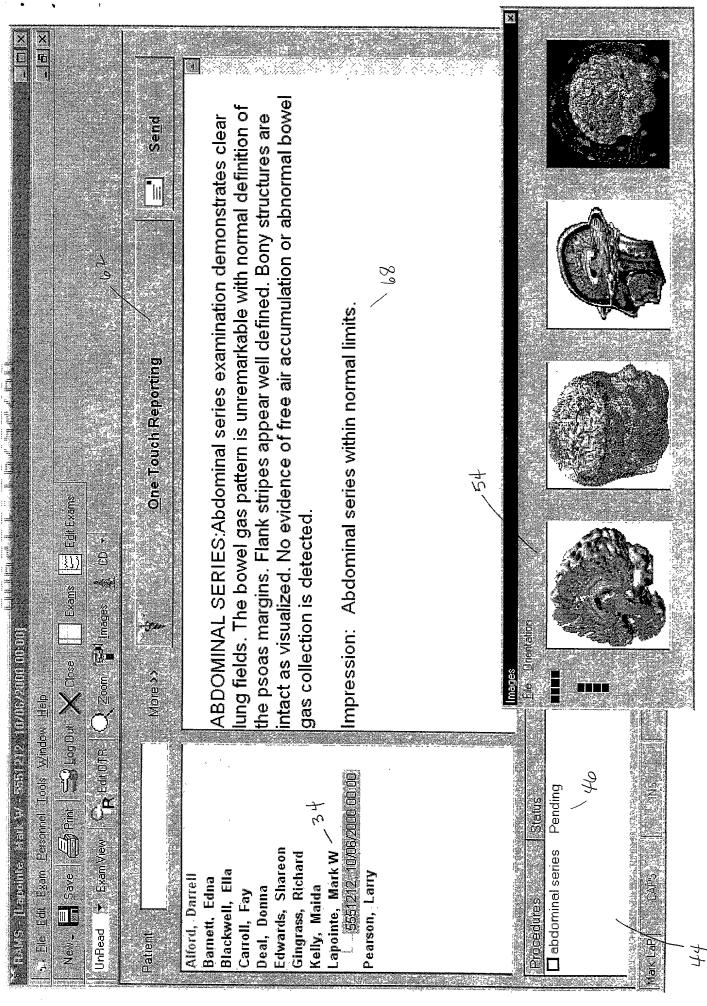

Figure 4

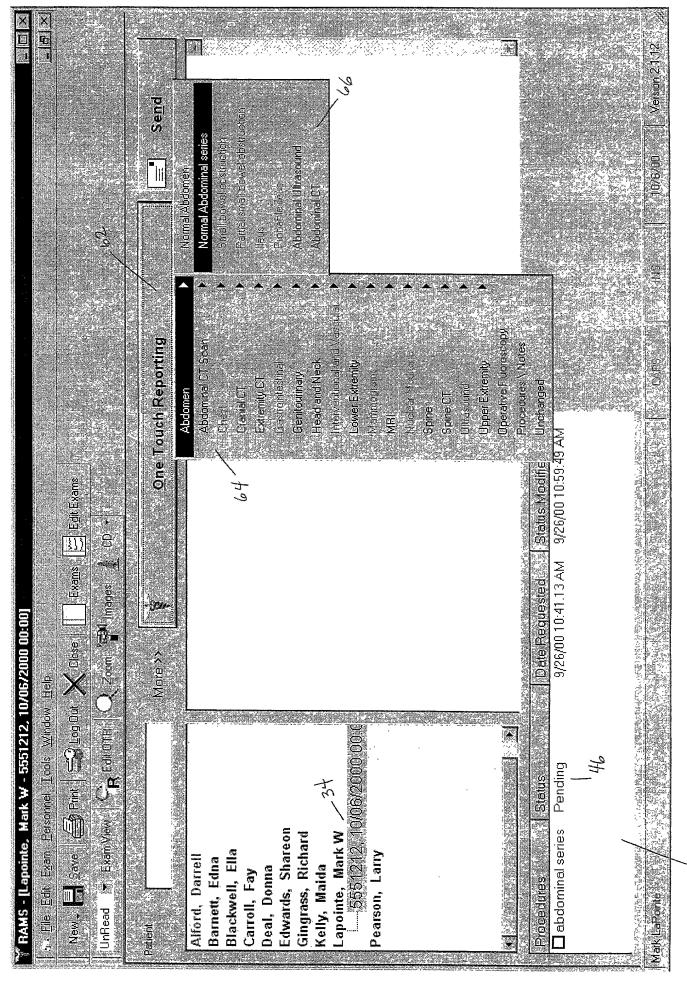

Figure 5

柚

🏋 RAMS - [Lapointe, Mark W - 5551212, 10/06/2000 00:00		× □
a. Elle Edit Exam Personnel Tools Window Help		X B
H. New . 🗐 Save . 🗐 Print 🔝 Log Out 🗡 Blose	Jut 🗡 Blose Exams; 🔟 Edit Exams e.g.	
UnRead 🔻 Exam View 두 Edit OFF 🔍 Zoom '탈' In	lages 💃 CD 🔻 😁	4.
Patient	Wöre:>	
Alford, Darrell Barnett, Edna Blackwell, Ella Carroll, Fay Deal, Donna Edwards, Shareon Gingrass, Richard Kelly, Maida Lapointe, Mark W ESSE(20000000	ABDOMINAL SERIES:Abdominal series examination demonstrates clear lung fields. The bowel gas pattern is unremarkable with normal definition of the psoas margins. Flank stripes appear well defined. Bony structures are intact as visualized. No evidence of free air accumulation or abnormal bowel gas collection is detected. Impression: Abdominal series within normal limits.	
Procedures Status	で Date Requested Status Modified	ī.
a bdominal series Pending 	9/26/00 10:41:13 AM 9/26/00 10:59.49 AM	
	10/6/00 Weiston 2.1 NA	esi E

Figure 6

村

Figure "1



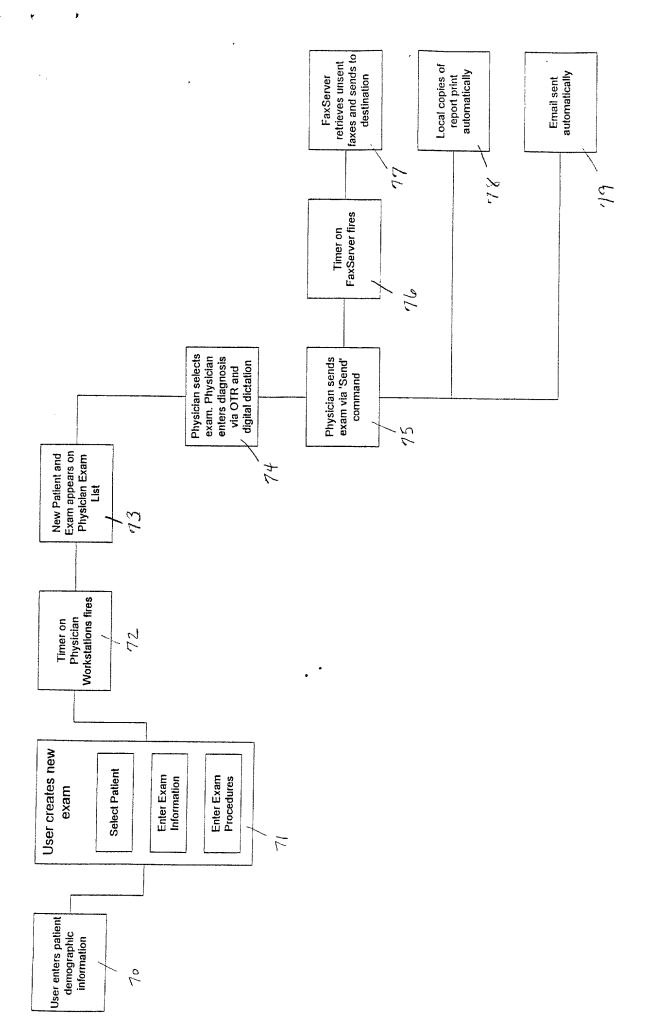

Tigare o